International Journal of Neurology and Brain Disorders

OPEN ACCESS Case Report



ISSN 2377-1348

DOI:10.15436/2377-1348.19.2517

Bilateral Rasmussen's Encephalitis in an African Child: A Case Report

Abiodun Idowu Okunlola^{1,2*}, Cecilia Kehinde Okunlola³, Olakunle Fatai Babalola^{1,2}, Olukemi Bamigboye-Taiwo^{4,5}, Adeline Adaje^{4,5}, Clifford Ezenwa Onyema^{4,5}

- ¹Department of Surgery, Federal Teaching Hospital, Ido-Ekiti, Nigeria
- ²Department of Surgery, Afe Babalola University, Ado-Ekiti, Nigeria
- ³Department of Clinical Pharmacology, University College Hospital, Ibadan, Nigeria
- ⁴Department of Paediatrics, Federal Teaching Hospital, Ido-Ekiti, Nigeria
- ⁵Department of Paediatrics, Afe Babalola University, Ado-Ekiti, Nigeria

*Corresponding author: Dr. Abiodun Idowu Okunlola, Department of Surgery, Federal Teaching Hospital, Ido-Ekiti/ Afe Babalola University, Ado-Ekiti, Nigeria, Tel: +2348038112012; E-mail: okunlolab@yahoo.com

Abstract

Rasmussen's encephalitis is a rare neurological disease characterized by unilateral hemispheric atrophy, focal intractable seizures, and progressive neurological deficits. The bilateral subtype is extremely rare with few reported cases in the literature. We present a seven year old boy with bilateral Rasmussen's encephalitis which could have been missed if there is no imaging facility. We also highlighted the possible associated etiological factors and sociocultural challenges in the management.

Keywords: Bilateral Rasmussen's Encephalitis; Intractable seizures; Hemispheric atrophy; Sociocultural challenges

Introduction

Rasmussen's Encephalitis has been described as an uncommon cause of childhood intractable seizures which usually presents as intractable focal seizures associated with progressive neurological decline and imaging findings of unilateral cerebral atrophy^[1-3]. Bilateral Rasmussen's encephalitis is reserved for cases in which both clinical and radiological findings are in keeping with the bilateral hemispheric deficit. The affected brain tissue shows chronic inflammatory histopathology and an autoimmune reaction has been suspected as an etiological factor^[3]. The average age at presentation is 6 years of age^[4]. In the acute stage, the neurological deficits that appear include cognitive deterioration and aphasia if the dominant hemisphere is affected^[5].

Management of Rasmussen's encephalitis is tailored to control epilepsy and modify disease progression with antiepileptic drugs, immune suppressants, immune modulators, plasmapheresis and intravenous immunoglobulin^[6]. Surgery is the only treatment modality of choice to provide complete seizure control, but it is usually offered to patients with established neurological deficits, such as hemiparesis^[4,7-10]. The choice of therapy needs to be reviewed for each patient with the treating physician, neurologist or pediatric neurologist, in order to provide an individually tailored therapy^[10].

Case Report

OQ was a-7-year old boy who was initially managed for probable cerebral malaria at a Private Hospital and he was referred to Federal Teaching Hospital Ido-Ekiti, Nigeria on account of refractory generalized tonic-clonic seizures of 6 weeks duration. There was a history of fever and diarrhoea at the onset of illness. There was no preceding

Received date: June 11, 2019 Accepted date: September 18, 2019 Published date: September 24, 2019

Citation: Okunlola, A.I., et al. Bilateral Rasmussen's Encephalitis in an African Child: A Case Report. (2019) Intl J Neuro Dis 6(2): 32-35.

Copy Rights: © 2019 Okunlola, A.I. This is an Open access article distributed under the terms of Creative Commons Attribution 4.0 International License.



illness. He was the third of 4 children, only male child of his parents. The parents were separated and he was residing with his maternal aunty. Examination revealed a young cachectic boy, with normal vital signs. He was awake but aphasic. His pupils were 3mm in size and pupillary response to light was brisk. The Brudzinski's and Kernig's signs were negative. He was spastic globally with flexion of the limbs and fisting of the hands worse on the right. The plantar response was extensor bilaterally. He had no dysmorphic feature, both the shape and size of his head were normal. His fontanelles were closed. The examination of other systems was normal. Cerebrospinal fluid (CSF) analysis was not suggestive of meningitis. An initial clinical diagnosis of encephalitis with neurological sequelae was made. Cranial CT scan (8 weeks post-ictus) showed extensive left hemispheric and right parietal cortical infarction with differential ventriculomegaly in favour of the left lateral ventricle and gross global brain atrophy (figure 1). The diagnosis of probable bilateral Rasmussen's encephalitis was made in view of refractory seizures and cranial CT scan findings. Brain MRI and EEG could not be obtained due to financial constraint. We planned to optimize the anticonvulsants and nutritional status but the parents declined further care and discharged against medical advice.

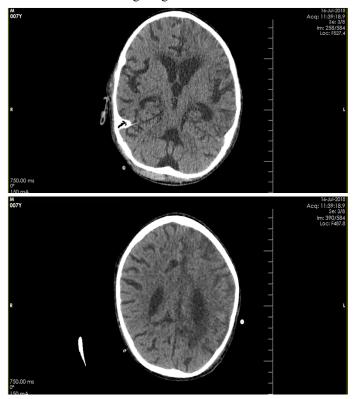

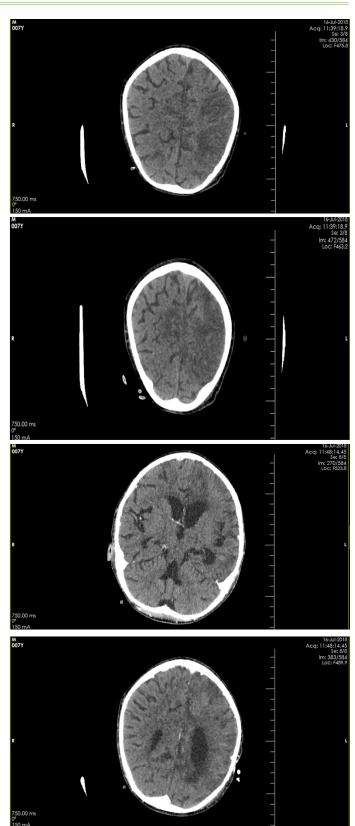

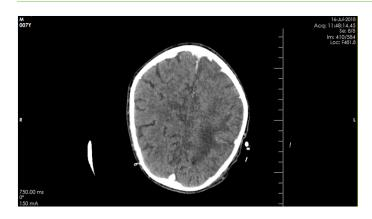

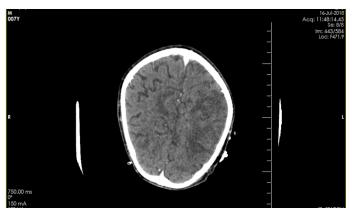

Discussion

Rasmussen's encephalitis is a rare neurological disease characterized by unilateral hemispheric atrophy, focal intractable seizures, and progressive neurological deficits^[3,6,11]. The bilateral subtype is extremely rare with few reported cases in the literature and the diagnosis is usually challenging^[3,10]. It tends to affect male more than females^[12-14]. The index patient was a male child that presented with intractable generalized seizures, progressive neurological deficit including global aphasia and cranial CT scan findings of bilateral cerebral infarctions worse on the left hemisphere which suggests a case of probable bilateral Rasmussen's encephalitis.

Cases of Rasmussen's encephalitis may not be as rare as previously documented because with the increasing availability of neuroimaging facilities, more cases are being reported[15,16]. The first neuroimaging facility in our region was acquired about 5 months prior to the presentation of this case of probable bilateral Rasmussen's encephalitis which could have been missed if there was no imaging facility. There was a preceding history of fever associated with diarrhoea in this patient which may suggest a viral aetiology^[17,18]. The response of Rasmussen's encephalitis to steroids may suggest an inflammatory and immunological process underlies the manifestation of this rare disease^[13]. For any inflammatory process, the immune effector cells or antibodies usually originate from the bloodstream, thus the encephalitis is expected to be bilateral^[3]. Poor socioeconomic status has been noted in a similar case of Rasmussen's encephalitis as in this index patient^[1]. Late referral and presentation could also have worsened the prognosis for this patient. Seizure disorders still carry a lot of stigmatization in our region. There is sociocultural

and religious belief that it is caused by a spiritual attack, for this reason, many victims of this type of disease tend to be taken out of the hospital for spiritual intervention which might have played out in this index case.

Conclusion

Bilateral Rasmussen's encephalitis is reported to be extremely rare with few reported cases in the literature but the trend may change with the increasing availability of neuroimaging facility in the rural communities. This may further strengthen the theory of immunological response to chronic inflammation.

Conflict of interest: Authors declare no conflict of interest.

References

- Akinkunmi, M., Salisu, M., Awosanya, G. Rasmussen Encephalitis In A Nigerian Child: A Case Report. (2009) Internet J Radiol 12(2): 1–7. PubMed | CrossRef | Others
- 2. Kumar, S., Ahmed, S., Ayub, S., et al. Rasmussen's Encephalitis: A Case Report. (2014) J Neurol Disord 2:1–2. PubMed | CrossRef | Others
- 3. Owolabi, M. Rasmussen's Encephalitis: An Overview. Dr Daisuke Hayasaka (Ed). (2011) ISBN: 978-953-307-741-3, InTech, 235–254.

 PubMed | CrossRef | Others
- 4. Terra-Bustamante, V.C., MacHado, H.R., Dos Santos Oliveira, R., et al. Rasmussen encephalitis: Long-term outcome after surgery. (2010) Childs Nerv Sys 25(5): 583-589.

PubMed | CrossRef | Others

- Li, T., Gao, Q., Luan, G. Rasmussen's Encephalitis: Clinical Features and Mechanisms Advances. (2016) J Autism Epilepsy 1: 1–7. PubMed | CrossRef | Others
- 6. Dawodu, C.O., Akinbo, D. Rasmussen's encephalitis. (2013) Niger J Clin Pract 16(11): 113–115.

 PubMed | CrossRef | Others
- 7. Chiang, K.L., Wong, T.T., Kwan, S.Y., et al. Finding on brain MRI mimicking focal cortical dysplasia in early Rasmussen's encephalitis: A case report and review. (2009) Childs Nerv Syst 25(11): 1501–1506.

 PubMed | CrossRef | Others
- 8. Nagahama, Y., Joshi, C., Dlouhy, B., et al. Functional hemispherotomy in Rasmussen syndrome in the absence of classic MRI findings. (2017) Epilepsy Behav Case Reports 7: 24–27.

PubMed | CrossRef | Others

- 9. Wang, Q., Zhu, Z., Wang, G., et al. Functional hemispherectomy for adult rasmussen encephalitis: a case report and literature review. (2017) Turk Neurosurg 1:1–5. PubMed | CrossRef | Others
- Sheybani, L., Schaller, K., Seeck, M., et al. Rasmussen's encephalitis: an update. Schweizer (2011) Arch FÜR Neurol UND Psychiatr 162: 225–231.
 PubMed | CrossRef | Others
- 11. Feindel, W. Theodore Brown Rasmussen (1910–2002): Epilepsy surgeon, Scientist, and Teacher. (2003) J Neurosurg



98: 631-637.

PubMed | CrossRef | Others

12. Deb, P., Sharma, M.C., Gaikwad, S., et al. Neuropathological spectrum of Rasmussen encephalitis. (2005) Neurol India 53(2): 156-161.

PubMed | CrossRef | Others

13. Rizvi, I., Beg, M., Ahmad, M., et al. Rasmussen's encephalitis in an adult. (2014) Indian Acad Clin Med 15(2): 150–152.

PubMed | CrossRef | Others

 Wang, D., Blumcke, I., Gui, Q., et al. Clinico-pathological investigations of Rasmussen encephalitis suggest multifocal disease progression and associated focal cortical dysplasia. (2013) Epileptic Disord 15(1): 32–43.

PubMed | CrossRef | Others

 Aggarwal, H., Jain, D., Mittal, A., et al. Rasmussen's Encephalitis: A Case Report and Literature Review. (2015) Turk J Neurol 21: 127–130.
 PubMed | CrossRef | Others

16. Pallangyo, P., Nicholaus, P., Makungu, H., et al. Case Report: A Case of Rasmussen's Encephalitis in a 9-year-old girl from Tanzania. (2016) Clin Case Reports, Res Trials 29: 27–29.

PubMed | CrossRef | Others

17. Bien, C.G., Granata, T., Antozzi, C., et al. Pathogenesis, diagnosis and treatment of Rasmussen encephalitis: A European consensus statement. (2005) Brain 128(Pt 3): 454–471.

PubMed | CrossRef | Others

18. Licona, R.T.S., Mazariegos-Rivera, A., Medina, M. Rasmussen's encephalitis. A case report. (2016) Int J Med Surg Sci 3(2): 849–854.

PubMed | CrossRef | Others

Submit your manuscript to Ommega Publishers and we will help you at every step:

- We accept pre-submission inquiries
- Our selector tool helps you to find the most relevant journal
- We provide round the clock customer support
- Convenient online submission
- Thorough peer review
- Inclusion in all major indexing services
- Maximum visibility for your research

Submit your manuscript at



https://www.ommegaonline.org/submit-manuscript